

skull



neck/spine



right humerus



scapula and clavicle



left radius and ulna



right radius and ulna



right hand

left hand



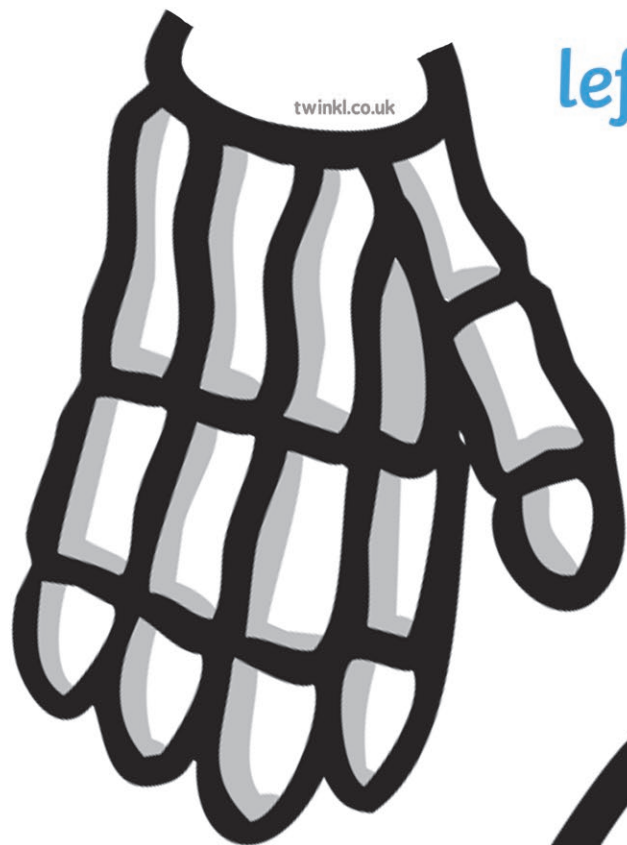

left and right feet



ribcage

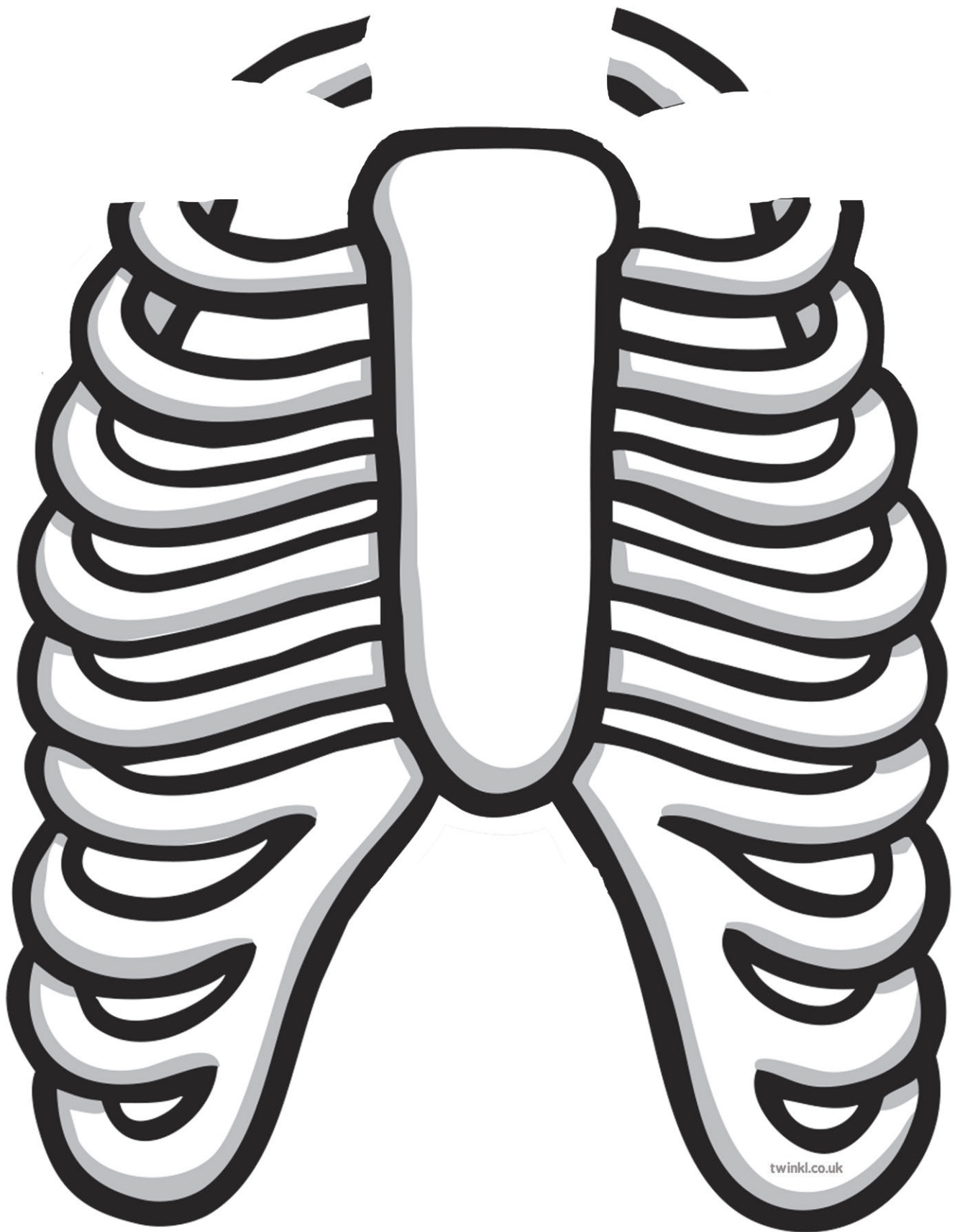

vertebra

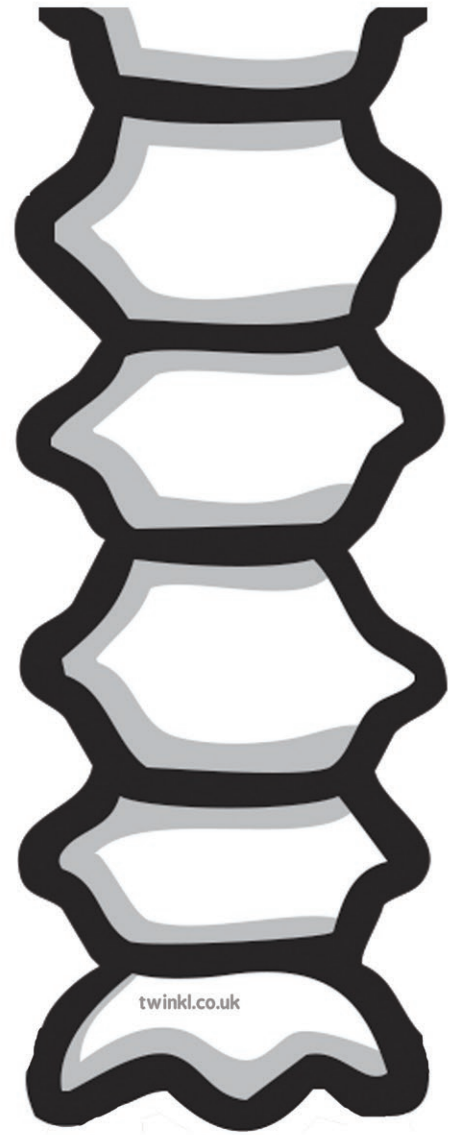

left humerus

left and right femur



pelvis



[twinkl.co.uk](https://www.twinkl.co.uk)

right and left tibia and fibula

